

ORIGINAL ARTICLE

Infection of the Carpathian brook lamprey (*Eudontomyzon danfordi* Regan, 1911) with a dermocystid parasite in the Tisza River Basin, Hungary

Boglárka Sellyei¹  | Gábor Cech¹  | Ádám Varga¹ | Kálmán Molnár¹  |
Csaba Székely¹  | Dóra Somogyi^{2,3}  | Krisztián Nyeste^{2,3}  | László Antal² 

¹Centre for Agricultural Research, Institute for Veterinary Medical Research, Budapest, Hungary

²Department of Hydrobiology, University of Debrecen, Debrecen, Hungary

³Pál Juhász-Nagy Doctoral School of Biology and Environmental Sciences, University of Debrecen, Debrecen, Hungary

Correspondence

László Antal, Department of Hydrobiology, University of Debrecen, Debrecen, Hungary.
Email: antal.laszlo@science.unideb.hu

Funding information

Higher Education Institutional Excellence Programme of the Ministry of Innovation and Technology in Hungary, Grant/Award Number: NKFIH-1150-6/2019; New National Excellence Program of the Ministry for Innovation and Technology in Hungary, Grant/Award Number: ÚNKP-20-3

Abstract

The Carpathian brook lamprey (*Eudontomyzon danfordi* Regan, 1911) is an endemic protected species of Cephalaspidomorphi in the Carpathian Basin. No parasites have become known from these jawless vertebrates to date. Here, the authors describe an infection from a single specimen manifesting in protuberant skin cysts 7–10 mm in diameter, scattered on the body surface. Similar dermal infection was observed in 25 of the 274 lampreys recorded in the population survey. Skin cysts filled with round spore-like structures of a dermocystid parasite were found. These particles measured 8–14 µm in diameter and had an about 0.5-µm-thick wall, and containing mainly a granular mass and a relatively scarce plasma. No hyphae were recorded. Despite conspicuous morphological changes in the skin, no inflammatory reactions were found. The molecular analysis of 18S rDNA showed similarity to dermocystid species of several fish species but differed from them approximately by 2%. This is the first record of a dermocystid parasite infecting a jawless vertebrate.

KEYWORDS

18S rDNA, carpathian brook lamprey, dermocystid parasite, histology, skin cysts

1 | INTRODUCTION

Up to now, three lamprey species have been recorded from the Carpathian Basin (Kottelat & Freyhof, 2007). The Ukrainian brook lamprey *Eudontomyzon mariae* (Berg, 1931) is known from the drainage of the Danube River, the range of Carpathian brook lamprey *Eudontomyzon danfordi* Regan, 1911 is restricted to the Upper Tisza region and its tributaries while the Danubian brook lamprey *Eudontomyzon vladkovi* Oliva & Zanandrea, 1959 is distributed in the drainage area of the upper and middle Danube region (Kottelat & Freyhof, 2007). During their larval stage they burrow in fine sediment and feed on detritus and microorganisms. After undergoing metamorphosis, the adults of *E. danfordi* become parasitic and attach to the body of live or dead fish.

Little is known about the parasitic infections caused in different genera of lampreys. Eight parasites, all of them helminths, were recorded from river lamprey *Lampetra fluviatilis* (Linnaeus, 1758) (Bikhovskaya-Pavlovskaya, 1964). Sobecka, Moskal, and Więcaszek (2009) collected data on 4 species of lampreys, and 10 helminth species were recorded from Ukrainian brook lamprey (*E. mariae*). Up to now, no parasitic protozoan species has been reported from *Eudontomyzon* spp.

Dermocystid parasites are worldwide common organisms. They inhabit a wide range of invertebrate and vertebrate animals (Glockling, Marshall, & Gleason, 2013), including fishes, amphibians, birds, mammals and even humans, for example *Rhinosporidium seeberi* (Breitschwerdt and Castellano, 1998; López, 2006; Lupi, Tying, & McGinnis, 2005; Mendoza, Taylor, & Ajello, 2002).

This is an open access article under the terms of the Creative Commons Attribution License, which permits use, distribution and reproduction in any medium, provided the original work is properly cited.

© 2020 The Authors. *Journal of Fish Diseases* published by John Wiley & Sons Ltd

In fishes, the occurrence of *Dermocystidium* spp. is the most common. The systematic position of the genus *Dermocystidium* Perez, 1907 was a subject of debate for a long time. Some authors, like Dyková and Lom (1992), argued that due to formation of hyphae, this organism is in phylogenetic relation with fungi. By phylogenetic analysis, Ragan et al. (1996) stated that this clade diverges near the animal–fungal dichotomy, and it is a type organism from which metazoa and fungi may have evolved. Mendoza et al. (2002) classified *Dermocystidium* species into the class Mesomycetozoea, as a group of microorganisms at the boundary between animals and fungi and this system remained accepted since then.

Mesomycetozoea (including the order Dermocystida) are an emerging and important parasites in fish and amphibians causing declines in the host populations, as the review by Rowley et al. (2013) presents vast number of examples from the past decades. In Hungary, *Dermocystidium* infections in fish have already been found in perch *Perca fluviatilis* Linnaeus, 1758, eel *Anguilla anguilla* (Linnaeus, 1758), common carp *Cyprinus carpio* Linnaeus, 1758 and crucian carp *Carassius carassius* (Linnaeus, 1758) (Csaba & Láng, 1991; Molnár, 1979; Molnár, Müller, Lefler, & Csorbai, 2008; Molnár & Sövényi, 1984).

Dermocystidium infection is a less known but common parasitosis in fish. The best-studied subject of fish dermocystidiosis is *D. percae* Reichenbach-Klinke, 1950 causing infection in perch (Morley, Campbell, & Lewis, 2008; Pekkarinen & Lotman, 2003; Pronin, 1976). Additionally, there are reports on devastating infections among salmonid fishes (Bruno, 2001; Olson & Holt, 1995) and infections of cyprinids are also common (Červinka, Vitovec, Lom, Hoška, & Kubů, 1974; Csaba & Láng, 1991; Dyková & Lom, 1992; Gjurčević, 2008; Molnár et al., 2008). Studies have been published on infection of the eel (Molnár & Sövényi, 1984; Wootten & McVicar, 1982). Moreover, there are publications from Africa and South America about dermocystidiosis as an emerging problem among cultured native and introduced fishes (Eiras & Silva-Souza, 2000; El-Mansy, 2008; Fujimoto et al., 2017; Steckert, Cardoso, Tancredo, Martins, & Jeronimo, 2019). More recently, Mahboub and Shaheen (2020) provided useful data on the prevalence, diagnosis and experimental challenge of *Dermocystidium* sp. infection in Nile tilapia (*Oreochromis niloticus*) in Egypt, while in Australia, Shamsi et al. (2020) reported on a heavy infection caused by a *Dermocystidium* sp. in Murray cod. No dermocystid infection has been known from the members of Cephalaspidomorphi until now.

In this paper, we report infection by a dermocystid parasite causing cysts on the skin of the Carpathian brook lamprey, which was collected from a small stream in the Tisza River basin.

2 | MATERIALS AND METHODS

2.1 | Sampling

Lampreys were collected with electric sampling equipment (Hans Grassl GmbH) as part of a sampling for a phylogenetic study on 18

April 2017 from the Kemence stream (48.429306°N 21.447389°E) in the Zemplén Mountains on the territory of Aggtelek National Park, Hungary. During the fishing, some specimens with skin cysts were noticed. Two hundred and seventy-four lampreys of a length from 15 to 20 cm were caught. Each lamprey was observed for a while in a portable fish tank and then released back into the stream. As the Carpathian brook lamprey is a strictly protected species in Hungary, we have killed only a single 16-cm-long (at least 4 years old) mature animal. The specimen was killed by severing the spinal cord (Addis et al., 2012) then cut into two pieces, and the anterior portion of the body was preserved for further investigations in 70% ethanol, and the posterior ones was in 10% buffered formalin.

2.2 | Morphological and histological methods

Pathological studies were performed in the laboratory of the Fish Parasitological and Pathological Team of the Institute for Veterinary Medical Research, Centre for Agricultural Research. A lamprey specimen having protuberant cysts in the skin was investigated under a preparation microscope, including examination of inner organs. A single cyst from the posterior part fixed in 10% buffered formalin was opened from which a small amount of white, tiny granular material was extracted. Thousands of spore-like particles found in this smear were studied under a light microscope.

Photographs and digital images were taken using an Olympus BX53 research microscope equipped with cellSens Entry image archiving software. The spore-like particles were measured on the basis of digital images.

A cross-sectional slice from the portion of the body segment fixed in 10% buffered formalin was routinely processed for histopathology. 4- to 5- μ m-thick sections were cut and stained with haematoxylin and eosin.

Histological description of tissues, where cysts were formed, was based upon the guidelines of Elliott (2011).

2.3 | Molecular methods

Genomic DNA was extracted from 80% ethanol fixed material obtained from the cysts using the Geneaid™ DNA Isolation Kit (Geneaid Biotech Ltd., New Taipei City, Taiwan) according to the manufacturer's instructions. Amplification and sequencing of the 18S rDNA were conducted using the primers (AmgF 5'-GTAGTCATATGCTTGCTC; AmgR 5'-TATTGCCTCAAACCTCCAT) described by González-Hernández et al. (2010). PCR was performed in 25- μ l total volumes containing <1 μ g DNA, 0.2 μ M of each primer, 200 μ M dNTPs (Thermo Fisher Scientific) and 1 unit of DreamTaq (Thermo Fisher Scientific) in a SimpliAmp Thermal Cycler with a PCR program including 3 min of initial denaturation at 95°C and 7 min of the final elongation at 72°C, then 35 cycles at 95°C for 30 s, 49°C for 30 s and 72°C for 90 s. The PCR products were electrophoresed in 1.0%



FIGURE 1 Carpathian brook lamprey (*Eudontomyzon danfordi* Regan, 1911) infected by large cysts of a dermocystid parasite. ($\times 2$)

agarose gels in Tris-acetate-EDTA (TAE) buffer gel, stained with 1% ethidium bromide and then purified with an EZ-10 Spin Column PCR Purification Kit (Bio Basic Inc., Markham, Canada). The purified PCR product of the 18S rDNA was sequenced with the PCR primers. ABI BigDye Terminator v3.1 Cycle Sequencing Kit was used for sequencing, and the sequences were read by an ABI 3100 Genetic Analyser.

The sequence fragments were assembled using MEGA 6.06 software (Tamura, Stecher, Peterson, Filipinski, & Kumar, 2013). The contiguous 18S rDNA sequences and the most similar dermocystid sequences from the GenBank based on BLAST matches were aligned with the CLUSTAL W software (Thompson, Higgins, & Gibson, 1994). DNA pairwise distances were calculated with the MEGA 6.06 software using the p-distance model. Phylogenetic analysis was performed via maximum likelihood (ML), and *Sphaerothecum destruens* and *S. caipira* were used as out-group. The data set was tested using MEGA 6.06 for the nucleotide substitution model of best fit, and the model shown by the Akaike information criterion (AIC) as the best fitting one was chosen (GTR + G + I model). Bootstrap values based on 1,000 resampled data sets were generated.

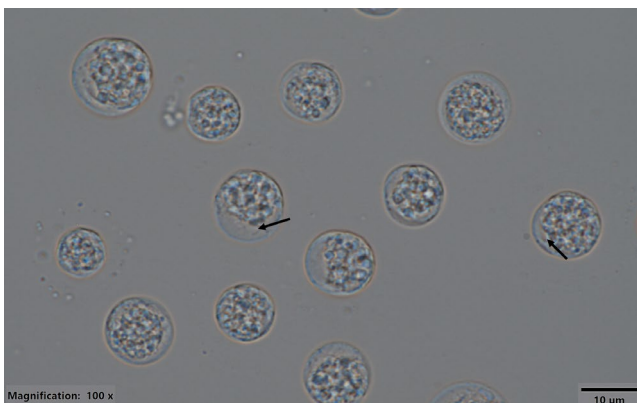

FIGURE 2 Light microscopic image of spore-like particles in smear extracted from the ruptured cyst

3 | RESULTS

Twenty-five out of the collected 274 Carpathian brook lamprey specimens (9.1%) showed protuberant cysts on the skin. Scattered on the body surface of the infected specimens, 1–10 (3.5 ± 3.4) cysts were found in the skin (Figure 1). On the single animal killed for further examination, 10 protuberant cysts 7–10 mm in diameter were situated in different parts of the body. In the smear excreted from the ruptured cyst, thousands of round spore-like particles were observed and 50 of them were measured 8–14 (10.49 ± 2.41) μm in diameter based on digital images (Figure 2). They had an approximately 0.5- μm -thick wall and a relatively scarce cytoplasm filled with granular mass. In some spore-like particles, the nucleus (arrows) could be identified among the granules.

In histological sections, the cyst emerges over the body surface, located in the hypodermis of the skin (Figures 3 and 4). The layers of the skin are observable in order, an epithelial layer, a thin basal lamina, a dermis composed of dense collagenous tissue, a thin brown pigmented layer which separates the dermis from the hypodermis and hypodermis (Figures 4 and 5). The cyst wall was mostly detached from the hypodermis, and close contact can be noticed at the basal part of the cyst over the skeletal muscle. The adipose tissue, a frequent component of the hypodermis, is only partly visible. In the present case, hyphal forms characteristic to numerous *Dermocystidium* sp. infections were not detected. Around the cyst, no inflammatory reaction was observed.

The material containing spores and collected from the cysts was subjected to DNA extraction and molecular examinations. PCR amplification and sequencing resulted an 1348-bp-long product. For sequence analysis, 39 related sequences from the GenBank were downloaded and aligned. The final alignment of 18S rDNA sequences of dermocystid species was 1,411 bp long, 1,166 positions were conservative, 244 were variable, and 191 of them were parsim-informative. Dermocystid parasite from the Carpathian brook lamprey was positioned in a monophyletic group (supported

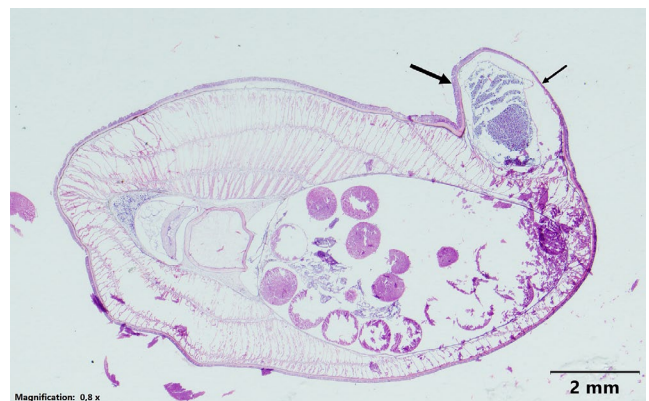

FIGURE 3 Histological cross section of a Carpathian brook lamprey with large cysts on its body surface (arrow) stained with haematoxylin and eosin (H&E). At the top of the cyst, the skin became thinner (small arrow)

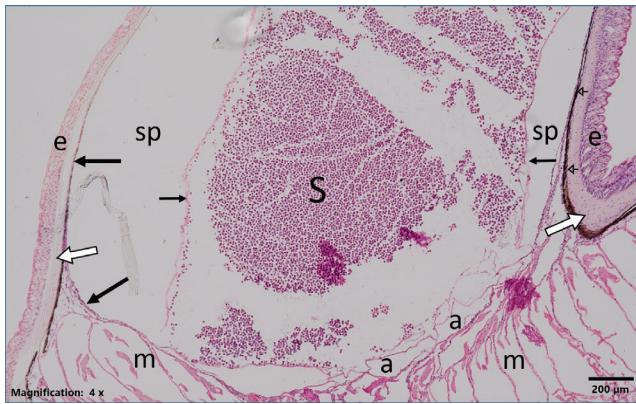

FIGURE 4 Histological section of the dermocystid cyst stained with H&E.; epidermis (e); dermis (white arrow); pigmented layer (blank arrow); hypodermis (black arrow); wall of the cyst (small arrow); spore-like particles in cyst (S); adipose tissue of the hypodermis (a); skeletal muscle (m)

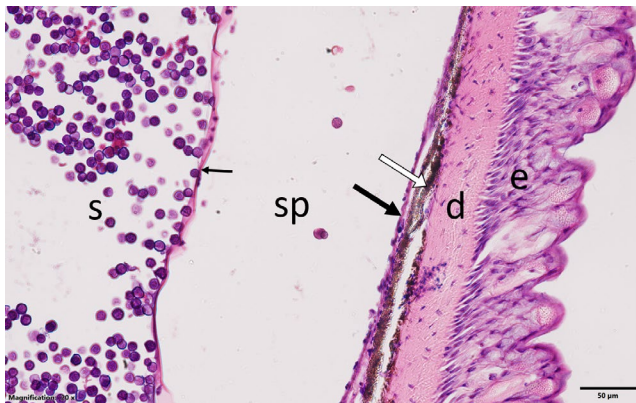

FIGURE 5 Enlarged section of Figure 4 showing the cyst and the skin layers of the fish. Spore-like particles in cyst (S); cyst wall (small arrow); space (SP) between the detached cyst wall and the hypodermis (black arrow); pigmented layer (white arrow); dermis (d); epidermis (e)

by high bootstrap values) with several dermocystid species like *Dermocystidium salmonis*, *D. hylarum*, *Rhinosporidium seeberi*, *Valentines rwandae*, and *Amphibiocystidium* species. However, the best-known member of dermocystids, *Dermocystidium percae*, was branched outside this group (Figure 6). The most similar sequences were *Dermocystidium salmonis* isolate (MN245010) from cardinal tetra (*Paracheirodon axelrodi*) with 98.4%, *Amphibiocystidium* sp. *viridescens* isolates (EF493028 and EF493029) from red-spotted newt (*Notophthalmus viridescens*) with 98.3% *Dermocystidium* sp. (U21336) from brook trout (*Salvelinus fontinalis*) with 98.0% and *Dermocystidium* sp. isolate from perch (*Perca fluviatilis*) with 98.0% sequence similarity (p-distances in order: 0.016; 0.017; 0.020 and 0.020). Other sequences from the monophyletic clade showed similarities between 96.5% and 97.8%. Taxa outside the clade, such as *Dermocystidium percae*, had much lower similarities (below 95%).

4 | DISCUSSION

Numerous different species of dermocystid parasites have been described worldwide, which infect freshwater and anadromous fishes produce gill infections, skin lesions, visceral diseases and eye infections (Feist, Longshaw, Hurrell, & Mander, 2004; Hassan, Osman, & Mahmoud, 2014; Mahboub & Shaheen, 2020; Molnár et al., 2008; Zhang & Wang, 2005). However, our study is the first finding of a dermocystid species as the first parasite ever recorded in the Carpathian brook lamprey belonging to the class of Cephalaspidomorphi.

Dermocystid infections are generally manifested as small round, oval or elongate cysts sometimes stuffed with long spore-producing hyphae (Dyková & Lom, 2007), with different locations and morphology of the spores, depending on the parasite species (Novotny & Smolova, 2006).

In the developmental cycle of several *Dermocystidium* sp., a small multicellular plasmodium grows and becomes confined within a distinct hyaline cyst wall, and then, the multinucleate cytoplasmic contents become segmented into uninucleate cells that are eventually transformed into a large number of spores (Bruno, 2001; Pekkarinen, Lom, Murphy, Ragan, & Dyková, 2003; Pekkarinen & Lotman, 2003). Mature spores contain a large central vacuole or refractile body the cytoplasm with the nucleus being restricted to a narrow peripheral layer (Dyková & Lom, 1992). The skin cyst that developed on the trunk of the Carpathian brook lamprey in the hypodermis differed from dermocystid infections found earlier in eel, common carp and crucian carp in Hungary (Csaba & Láng, 1991; Molnár et al., 2008; Molnár & Sövényi, 1984).

The wall of the cyst of this species was very thin, in contrast to the cyst walls of other species described by Molnár and Sövényi (1984) and Feist et al. (2004) from the eel and the bullhead *Cottus gobio* Linnaeus, 1758, respectively.

Within the cyst, only separate spore-like particles were found that inside structures did not resemble to mature *Dermocystidium* spores and hyphal forms were not present.

A possible reason for this might be that the infection was only in an early stage of infection. It is known from the work of Červinka et al. (1974) that in the early stages of development, the spores show a much more granular structure than the more mature ones that are characterized by a ring shape.

Pekkarinen and Lotman (2003) and Pekkarinen et al. (2003) who studied the development of *Dermocystidium percae* and *D. fennicum* found that developing spores have granulated structure similarly to the spore-like particles in present study. The lack of mature spores does not make well-grounded to identify the species found by us as a *Dermosporidium* sp.; therefore, we referring it as dermocystid parasite.

Sampling further lamprey specimens and conducting a more detailed study for finding the expected mature stages of the parasite is problematic. Carpathian brook lamprey species is a strictly protected animal, and due to its hidden lifestyle in the mud, the collection is limited to a few days during the spawning period.

FIGURE 6 Phylogenetic tree of the partial 18S rDNA sequences of the dermocystid parasite detected in Carpathian brook lamprey (GenBank accession no.: MT373572) compared with reference isolates (with accession numbers) obtained from GenBank. The tree was derived by maximum-likelihood analysis (MEGA 6.06) of a 1411-bp region. Bootstrap support values (>75%), indicated at the nodes, were obtained from 1,000 bootstrap replicates and are reported as percentages. Scale bar indicates the number of nucleotide substitutions per site.

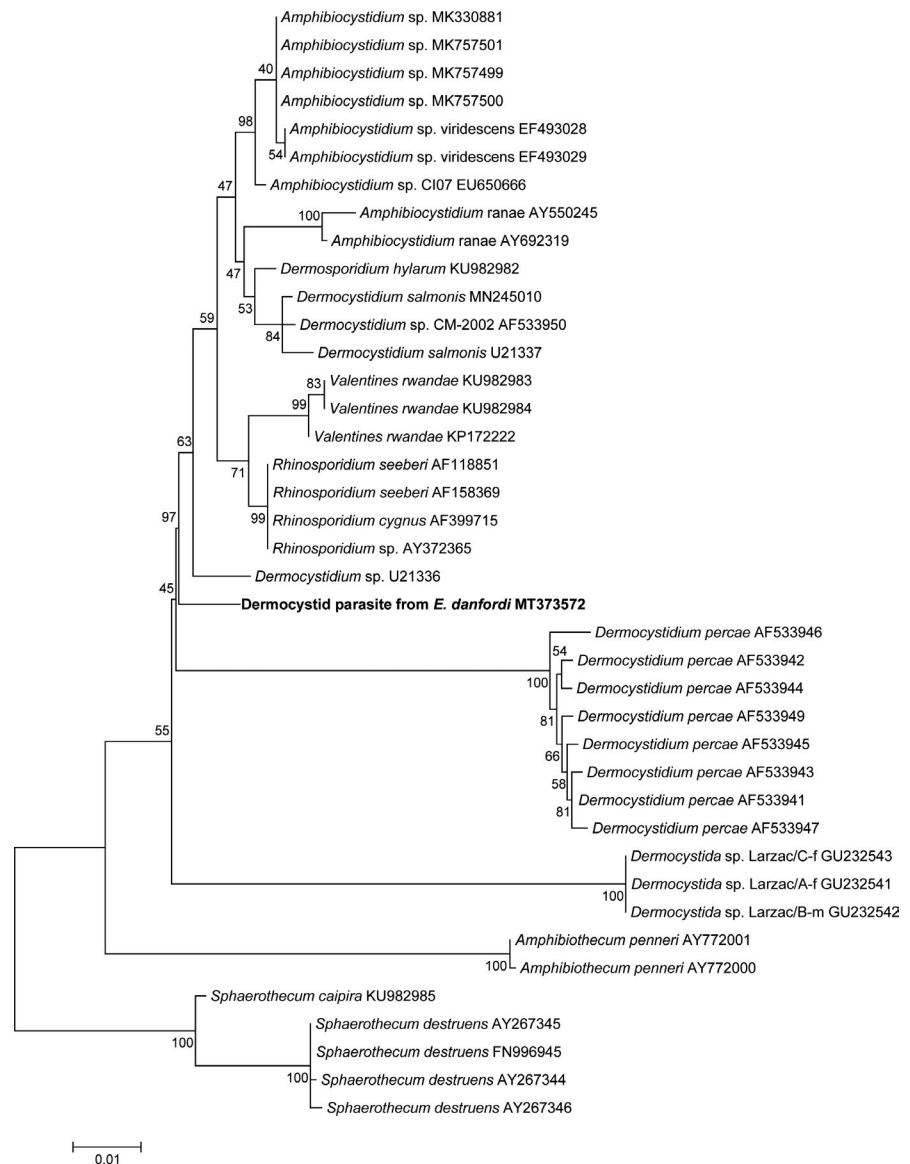

Despite these morphological differences, the molecular results clearly proved that our species is related to the *Dermocystidium* species known from salmonid and percid fishes, but the phylogenetic distance is remarkable. No other species could be regarded as a close relative; the phylogenetic position of the new species is distinct from that of other members of the *Dermocystidium* genus. The 18S rDNA sequences clearly define this species as a new member of dermocystids, which makes sense in view of the phylogenetic distances between the hosts.

However, it is remarkable that the studied parasite of the Carpathian brook lamprey is positioned among dermocystids of teleost fishes. Petromyzontiformes, as a members of the class Cephalaspidomorphi, have a basal and distinct phylogenetic position beside the infraphylum Gnathostomata (jawed vertebrates) including bony fishes.

However, tetrapods are phylogenetically much closer relatives to bony fish than to lampreys and their relatives. Considering this fact, it should be emphasized that this is the first record of

a dermocystid parasite from a separate and phylogenetically basal vertebrate taxon, the Cephalaspidomorphi. Their presence in lampreys can be explained by the fact that pathogens in Mesomycetozoa are true generalists (Gozlan et al., 2014), and therefore, it is possible that dermocystid species can parasitize a broad range of taxa including Petromyzontiformes in addition to bony fishes.

ACKNOWLEDGEMENTS

The authors express their thanks to László Lontay, ranger of the Aggtelek National Park Directorate for assistance in the field. Dóra Somogyi was supported by the ÚNKP-20-3 New National Excellence Program of the Ministry for Innovation and Technology in Hungary. The research was also supported by the Higher Education Institutional Excellence Programme (NFKFIH-1150-6/2019) of the Ministry of Innovation and Technology in Hungary, within the framework of the 4th thematic programme of the University of Debrecen.

CONFLICT OF INTEREST

The authors declare no conflict of interest.

ETHICAL APPROVAL

This study was carried out following relevant national and international guidelines pertaining to the care and welfare of fish. The collection and storage of the samples were approved by the National Inspectorate for Environment, Nature and Water, Hungary (permission number: OKTF-KP/3460-27/2016).

DATA AVAILABILITY STATEMENT

The data that support the findings of this study are available from the corresponding author upon reasonable request.

ORCID

Boglárka Sellyei  <https://orcid.org/0000-0002-1926-8256>

Gábor Cech  <https://orcid.org/0000-0003-4060-4522>

Kálmán Molnár  <https://orcid.org/0000-0002-6138-7929>

Csaba Székely  <https://orcid.org/0000-0001-8831-9099>

Dóra Somogyi  <https://orcid.org/0000-0003-2486-1414>

Krisztián Nyeste  <https://orcid.org/0000-0002-9848-7608>

László Antal  <https://orcid.org/0000-0001-9831-1429>

REFERENCES

- Addis, M. F., Pisanu, S., Preziosa, E., Bernardini, G., Pagnozzi, D., Roggio, T., ... Terova, G. (2012). 2D-DIGE/MS to investigate the impact of slaughtering techniques on postmortem integrity of fish filet proteins. *Journal of Proteomics*, 75(12), 3654–3664. <https://doi.org/10.1016/j.jprot.2012.04.021>
- Bikhovskaya-Pavlovskaya, I. E. (1964). *Key to parasites of freshwater fish of the U.S.S.R [Opredelitel parazitov presnovodnykh rib SSSR]*. (p. 764). Moscow–Leningrad, Russia: Academy of Science of the U.S.S.R. Zoological Institute. (in Russian).
- Breitschwerdt, E. B., & Castellano, M. C. (1998). Rhinosporidiosis. In C. E. Greene (Ed.), *Infectious Diseases of the Dog and Cat* (pp. 402–404). Philadelphia, PA: WB Saunders Company.
- Bruno, D. W. (2001). *Dermocystidium* sp. in Scottish Atlantic salmon, *Salmo salar*: Evidence for impact on fish in marine fish farms. *Bulletin of the European Association of Fish Pathologists*, 21, 209–213.
- Červinka, S., Vitovec, J., Lom, J., Hoška, J., & Kubů, F. (1974). Dermocystidiosis – a gill disease of the carp due to *Dermocystidium cyprini* n. sp. *Journal of Fish Biology*, 6, 689–699. <https://doi.org/10.1111/j.1095-8649.1974.tb05112.x>
- Csaba, G., & Láng, M. (1991). Appearance of *Dermocystidium erschowi* infecting the skin of the common carp in Hungary. (A ponty bőrében élősködő *Dermocystidium erschowi* megjelenése hazánkban). *Halászat*, 84, 109–111. (in Hungarian).
- Dyková, I., & Lom, J. (1992). New evidence of fungal nature of *Dermocystidium koi* Hoshina and Sahara, 1950. *Journal of Applied Ichthyology*, 8, 180–185. <https://doi.org/10.1111/j.1439-0426.1992.tb00681.x>
- Dyková, I., & Lom, J. (2007). *Histopathology of Protistan and Myxozoan Infections in Fishes: An Atlas*. Praha, Czech Republic: Academia.
- Eiras, J. C., & Silva-Souza, A. T. (2000). *Dermocystidium* infection in *Trichomycterus* sp. (Osteichthyes, Trichomycteridae). *Parasite*, 7, 323–326. <https://doi.org/10.1051/parasite/2000074323>
- Elliott, D. G. (2011). The Many Functions of Fish Integument. In A. P. Farrell (Ed.), *Encyclopedia of Fish Physiology: From Genome to Environment* (pp. 471–475). San Diego: Academic Press.
- El-Mansy, A. (2008). A new finding of *Dermocystidium*-like spores in the gut of cultured *Oreochromis niloticus*. *Journal of Global Veterinary Research and Development*, 2, 369–371.
- Feist, S. W., Longshaw, M., Hurrell, R. H., & Mander, B. (2004). Observations of *Dermocystidium* sp. infections in bullheads, *Cottus gobio* L., from a river in southern England. *Journal of Fish Diseases*, 27, 225–231. <https://doi.org/10.1111/j.1365-2761.2004.00535.x>
- Fujimoto, R. Y., Couto, M. V. S., Sousa, N. C., Diniz, D. G., Madi, R. R., Martins, M. L., & Eiras, J. C. (2017). *Dermocystidium* sp. infection in farmed hybrid fish *Colossoma macropomum* × *Piaractus brachyomus* in Brazil. *Journal of Fish Diseases*, 41, 565–568. <https://doi.org/10.1111/jfd.12761>
- Gjurčević, E., Bambir, S., Kozarić, Z., Kužir, S., Gavrilović, A., & Pašalic, I. (2008). *Dermocystidium* infection in common carp broodstock (*Cyprinus carpio* L.) from Croatia. *Bulletin of the European Association of Fish Pathologists*, 28, 222–229.
- Glockling, S. L., Marshall, W. L., & Gleason, F. H. (2013). Phylogenetic interpretations and ecological potentials of the Mesomycetozoea (Ichthyosporidia). *Fungal Ecology*, 6, 237–247. <https://doi.org/10.1016/j.funeco.2013.03.005>
- González-Hernández, M., Denoël, M., Duffus, A. J. L., Garner, T. W. J., Cunningham, A. A., & Acevedo-Whitehouse, K. (2010). Dermocystid infection and associated skin lesions in free-living palmate newts (*Lissotriton helveticus*) from Southern France. *Parasitology International*, 59, 344–350. <https://doi.org/10.1016/j.parint.2010.04.006>
- Gozlan, R. E., Marshall, W. L., Lilje, O., Jessop, C. N., Gleason, F. H., & Andreou, D. (2014). Current ecological understanding of fungal-like pathogens of fish: What lies beneath? *Frontiers in Microbiology*, 5, 62. <https://doi.org/10.3389/fmicb.2014.00062>
- Hassan, M. A., Osman, H. A. M., & Mahmoud, M. A. (2014). Studies on dermocystidiosis (Yellow Muscle Disease) among some marine fishes of Arabian Gulf and red sea coast, Jeddah, Saudi Arabia. *Middle-East Journal of Scientific Research*, 22(4), 478–487.
- Kottelat, M., & Freyhof, J. (2007). *Handbook of European Freshwater Fishes* (p. 646). Kottelat, Cornol, Switzerland and Freyhof, Berlin, Germany.
- López, A. (2006). Respiratory system, thoracic cavity, and pleura. In M. D. McGavin, & J. F. Zachari (Eds.), *Pathologic Basis of Veterinary Diseases* (pp. 463–558). New York, NY: Elsevier.
- Lupi, O., Tyring, S. K., & McGinnis, M. R. (2005). Tropical dermatology: Fungal tropical diseases. *Journal of the American Academy of Dermatology*, 53, 931–951. <https://doi.org/10.1016/j.jaad.2004.10.883>
- Mahboub, H. H., & Shaheen, A. A. (2020). Prevalence, diagnosis and experimental challenge of *Dermocystidium* sp. infection in Nile tilapia (*Oreochromis niloticus*) in Egypt. *Aquaculture*, 516, 734556. <https://doi.org/10.1016/j.aquaculture.2019.734556>
- Mendoza, L., Taylor, J. W., & Ajello, L. (2002). The class Mesomycetozoea: A group of microorganisms at the animal-fungal boundary. *Annual Review of Microbiology*, 56, 315–344. <https://doi.org/10.1146/annurev.micro.56.012302.160950>
- Molnár, K. (1979). Protozoan parasites of fish species indigenous in Hungary. *Parasitologia Hungarica*, 12, 5–8.
- Molnár, K., Müller, T., Lefler, K. K., & Csorbai, B. (2008). *Dermocystidium* infection in the eye of crucian carp (*Dermocystidium fertőzőttség széles kárász szemében*). *Magyar Állatorvosok Lapja*, 130, 53–56. (in Hungarian).
- Molnár, K., & Sövényi, J. (1984). *Dermocystidium anguillae* infection in elvers cultured in Hungary. *Aquacultura Hungarica* (Szarvas), 4, 71–78.
- Morley, N. J., Campbell, C., & Lewis, J. W. (2008). The occurrence and distribution of *Dermocystidium percae* (Mesomycetozoea) in perch (*Perca fluviatilis*) in the lower Thames Valley, UK. *Journal of Applied Ichthyology*, 24, 629–631. <https://doi.org/10.1111/j.1439-0426.2008.01109.x>
- Novotny, L., & Smolova, J. (2006). *Dermocystidium* sp. in the skin of the common carp (*Cyprinus carpio*) in the Czech Republic. *Bulletin of the European Association of Fish Pathologists*, 26, 125–127.

- Olson, R. E., & Holt, R. A. (1995). The gill pathogen *Dermocystidium salmonis* in Oregon salmonids. *Journal of Aquatic Animal Health*, 7, 111–117. [https://doi.org/10.1577/1548-8667\(1995\)007<0111:TGPDSL>2.3.CO;2](https://doi.org/10.1577/1548-8667(1995)007<0111:TGPDSL>2.3.CO;2)
- Pekkarinen, M., Lom, J., Murphy, C. A., Ragan, M. A., & Dyková, I. (2003). Phylogenetic position and ultrastructure of two *Dermocystidium* species (Ichthyosporae) from the Common Perch (*Perca fluviatilis*). *Acta Protozoologica*, 42, 287–307.
- Pekkarinen, M., & Lotman, K. (2003). Occurrence and life cycles of *Dermocystidium* species (Mesomycetozoea) in the perch (*Perca fluviatilis*) and ruff (*Gymnocephalus cernuus*) (Pisces: Perciformes) in Finland and Estonia. *Journal of Natural History*, 37, 1155–1172. <https://doi.org/10.1080/00222930110120999>
- Pronin, N. M. (1976). Distribution of *Dermocystidium percae* in the lakes of Trans-Baikallen and some aspects of epizootiology and aethiology of young perch's dermocystidiosis (pp. 104–117). Sverdlovsk: Bolesni I Parasiti Rib. (in Russian).
- Ragan, M. A., Goggin, C. L., Cawthorn, R. J., Cerenius, L., Jamieson, A. V. C., Plourde, S. M., ... Gutell, R. R. (1996). A novel clade of protistan parasites near the animal-fungal divergence. *Proceedings of the National Academy of Sciences of the United States of America*, 93, 11907–11912. <https://doi.org/10.1073/pnas.93.21.11907>
- Rowley, J. J. L., Gleason, F. H., Andreou, D., Marshall, W. L., Lilje, O., & Gozlan, R. (2013). Impacts of mesomycetozoean parasites on amphibian and freshwater fish populations. *Fungal Biology Reviews*, 27, 100–111. <https://doi.org/10.1016/j.fbr.2013.09.002>
- Shamsi, S., Zhu, X., Barton, D. P., Dang, M., Freire, R., & Nowak, B. F. (2020). *Dermocystidium* sp. infection in farmed Murray cod, *Maccullochella peelii*. *Aquaculture*, 528. <https://doi.org/10.1016/j.aquaculture.2020.735596>
- Sobecka, E., Moskal, J., & Więcaszek, B. (2009). Checklist of the pathogens of lamprey species of Poland. *International Journal of Oceanography and Hydrobiology*, 38, 129–137. <https://doi.org/10.2478/v10009-009-0015-7>
- Steckert, L. D., Cardoso, L., Tancredo, K. R., Martins, M. L., & Jeronimo, G. T. (2019). *Dermocystidium* sp. in the gills of farmed *Oreochromis niloticus* in Brazil. *Anais da Academia Brasileira de Ciencias*, 91, e20180959. <https://doi.org/10.1590/0001-3765201920180959>
- Tamura, K., Stecher, G., Peterson, D., Filipski, A., & Kumar, S. (2013). MEGA6: Molecular evolutionary genetics analysis version 6.0. *Molecular Biology and Evolution*, 30, 2725–2729. <https://doi.org/10.1093/molbev/mst197>
- Thompson, J. D., Higgins, D. G., & Gibson, T. J. (1994). CLUSTAL W: Improving the sensitivity of progressive multiple sequence alignment through sequence weighting, position-specific gap penalties and weight matrix choice. *Nucleic Acids Research*, 22, 4673–4680. <https://doi.org/10.1093/nar/22.22.4673>
- Wootton, R., & McVicar, A. H. (1982). *Dermocystidium* from cultured eels, *Anguilla anguilla* L., in Scotland. *Journal of Fish Diseases*, 5, 215–222. <https://doi.org/10.1111/j.1365-2761.1982.tb00476.x>
- Zhang, Q., & Wang, Z. (2005). *Dermocystidium* sp. infection in cultured juvenile catfish *Silurus meridionalis* in China. *Diseases of Aquatic Organisms*, 65, 245–250. <https://doi.org/10.3354/dao065245>

How to cite this article: Sellyei B, Cech G, Varga Á, et al. Infection of the Carpathian brook lamprey (*Eudontomyzon danfordi* Regan, 1911) with a dermocystid parasite in the Tisza River Basin, Hungary. *J Fish Dis*. 2020;00:1–7. <https://doi.org/10.1111/jfd.13259>