



Case Report

A dramatic rise in serum ACE2 activity in a critically ill COVID-19 patient



Béla Nagy Jr^{a,*}, Zsolt Fejes^a, Zoltán Szentkereszty^b, Renáta Sütő^b, István Várkonyi^c, Éva Ajzner^d, János Kappelmayer^a, Zoltán Papp^{e,f}, Attila Tóth^{e,f}, Miklós Fagyas^e

^a Department of Laboratory Medicine, Faculty of Medicine, University of Debrecen, Debrecen, Hungary

^b Intensive Care Unit, Gyula Kenézy University Hospital, Debrecen, Hungary

^c Department of Infectious Diseases, Gyula Kenézy University Hospital, University of Debrecen, Debrecen, Hungary

^d Central Laboratory, András Józsa University Hospital, Nyíregyháza, Hungary

^e Division of Clinical Physiology, Department of Cardiology, Faculty of Medicine, University of Debrecen, Debrecen, Hungary

^f HAS-UD Vascular Biology and Myocardial Pathophysiology Research Group, Hungarian Academy of Sciences, Budapest, Hungary

ARTICLE INFO

Article history:

Received 21 October 2020

Received in revised form 14 November 2020

Accepted 21 November 2020

Keywords:

COVID-19

ACE2

Endothelial cell

Inflammation

Biomarker

ABSTRACT

Endothelial cells express surface angiotensin-converting enzyme 2 (ACE2), the main receptor for severe acute respiratory syndrome coronavirus 2 (SARS-CoV-2) that promotes the infection of endothelial cells showing activation and damage. Bronchoalveolar lavage fluid from coronavirus disease-2019 (COVID-19) subjects showed a critical imbalance in the renin-angiotensin-aldosterone system with the upregulated expression of ACE2. Recently, intravenous recombinant ACE2 was reported as an effective therapy in severe COVID-19 by blocking the viral entry to target cells. Here, we present a case of a critically ill COVID-19 patient with acute respiratory distress syndrome where circulating ACE2 was first measured to monitor disease prognosis. ACE2 activity increased about 40-fold over the normal range and showed a distinct time course as compared to 2–3-fold higher levels of endothelium biomarkers. Although the level of soluble E-selectin followed the clinical status of our patient similar to ferritin and IL-6 levels, the dramatic rise in serum ACE2 activity may act as an endogenous nonspecific protective mechanism against SARS-CoV-2 infection that preceded the recovery of our patient.

© 2020 The Author(s). Published by Elsevier Ltd on behalf of International Society for Infectious Diseases.

This is an open access article under the CC BY license (<http://creativecommons.org/licenses/by/4.0/>).

Introduction

Coronavirus disease 2019 (COVID-19) represents a mild course in the majority of cases, but about one-fifth of the patients develop clinical complications, such as acute respiratory distress syndrome (ARDS), severe thrombocytopenia, venous thromboembolism, and a systemic hyperinflammatory response (Huang et al., 2020; Martincic et al., 2020). The latter disorder is accompanied by lymphopenia, decreased interferon- γ expression in CD4⁺ T cells, and upregulated cytokine levels (e.g., interleukin-6, IL-6) that may lead to the development of a “cytokine storm” in severe COVID-19 (Pedersen and Ho, 2020). Endothelial cells express angiotensin-converting enzyme 2 (ACE2) on their surface, the main receptor for severe acute respiratory syndrome coronavirus 2 (SARS-CoV-2) (Hoffmann et al., 2020; Zhang et al., 2020). It has been proposed that intravenous recombinant ACE2 treatment represents an effective therapy in severe COVID-19 cases by blocking the viral entry to the target cells

(Zoufaly et al., 2020). ACE2 promotes SARS-CoV-2 infection of endothelial cells, which evokes endothelial activation and damage resulting in the substantial release of von Willebrand factor from Weibel-Palade bodies (Escher et al., 2020) and enhanced serum levels of soluble adhesion molecules (e.g., vascular adhesion molecule-1, VCAM-1) (Tong et al., 2020). In parallel, bronchoalveolar lavage fluid samples from COVID-19 subjects showed a critical imbalance in the renin-angiotensin-aldosterone system with the upregulated expression of ACE2, renin and kallikrein enzymes (Garvin et al., 2020). Nevertheless, interactions among the above variables and their impact on the clinical outcome is poorly understood. Here, we present a case of a critically ill COVID-19 patient with ARDS who was successfully treated with tocilizumab, corticosteroids, intravenous immunoglobulin (IVIG), and concomitant antimicrobial therapies, whereby circulating ACE2 levels and soluble adhesion markers of endothelial cell injury were followed along the clinical course.

Case report

A 69-year-old male patient with hypertension, arrhythmia, and benign prostate hyperplasia was admitted to the Department of

* Corresponding author.

E-mail address: nagy.bela@med.unideb.hu (B. Nagy).

Infectious Diseases, University Hospital, Debrecen following 5 days of upper respiratory symptoms and fever. Reverse transcription polymerase chain reaction (RT-qPCR) test of a nasopharyngeal swab was positive for SARS-CoV-2. Blood tests on admission showed a white blood cell count of 5.7 G/L with a lymphocyte count of 0.97 G/L, hemoglobin of 111 G/L, C-reactive protein (CRP) of 87.7 mg/L, creatinine of 95 μ mol/L, and ferritin of 751 μ g/L. Antibiotics (ceftriaxone and azithromycin) with antiviral darunavir were initiated. Three days after admission, following a rapid deterioration of his clinical condition with the development of ARDS, he was transferred to the intensive care unit (ICU). Chest X-ray and CT-scan showed bilateral ground-glass opacities admixed with patchy areas of consolidation in the central and peripheral portions of the lung (Suppl. Figure 1 A and B), thus, invasive ventilation (APRV for 17 days) with 11 courses of prone positioning, sedation, and norepinephrine administration were initiated (Suppl. Figure 1C). At that stage, CRP was moderately elevated (109 mg/L), while the ferritin level was over 2000 μ g/L.

Consecutive blood tests indicated gradually increasing serum IL-6 levels reaching a peak of 10,729 ng/L in a “cytokine storm” after 2 days of ICU admission, therefore, anti-IL-6 receptor tocilizumab was empirically administered (Merad and Martin, 2020), and thereafter a remarkable IL-6 decline to 110.4 ng/L was observed (Figure 1A). In the next 8 days, the patient received intravenous piperacillin/tazobactam (3×4 g/0.5 g/day), hydroxychloroquine (1×0.5 g/day), and methylprednisolone (80 mg/day) (Suppl. Figure 1C). On the tenth ICU day, renal insufficiency developed with elevated serum urea levels (27.6 mmol/L), which resolved conservatively. Subsequently, IL-6 concentration raised again up to 551 ng/L in the presence of normal CRP (0.6 mg/L) and high ferritin levels (1631 μ g/L) at a body temperature of 40 °C and increased norepinephrine demand. Extended spectrum of antibiotic therapy (teicoplanin, meropenem) with antifungal regimens (fluconazole and caspofungin) and a 5-day course of IVIG were

commenced. By day 19, improved oxygenation was noticed, and chest CT-scan showed a moderate regression in pulmonary consolidations. Repeated RT-qPCR tests suggested that the patient became negative for SARS-CoV-2. The ventilatory support could be gradually reduced translating to pressure support ventilation, but due to severe ICU-acquired muscle weakness (ICUAW) weaning could not be completed until day 37. The tracheostomy tube was finally removed on day 50 (Suppl. Figure 1C). No neurological complications were revealed. Serum IL-6 level consistently decreased with lowering ferritin values (Figure 1A and B). The patient was fully mobilized and then discharged from ICU in a stable clinical condition after 10 weeks from the onset of symptoms. Blood tests at discharge showed normal IL-6 (9.1 ng/L) and ferritin (211.6 μ g/L) concentrations. No thrombotic complication and thrombocytopenia developed, D-dimer was only slightly elevated (between 0.8 and 4.0 mg FEU/L), while platelet count remained moderately decreased (between 102 and 178 G/L) during ICU treatment. Using an automated SARS-CoV-2 IgG test, seropositivity was detected 3 weeks after the onset of disease (data not shown).

In parallel with routinely measured laboratory parameters mentioned above, we investigated the time courses of serum ACE2 activity (Figure 1A) and soluble adhesion markers of endothelial cell injury (Figure 1B–D). Compared to formerly measured serum ACE2 levels of healthy individuals and hypertensives (16.2 ± 0.8 mU/L and 24.8 ± 0.8 mU/L, respectively) (Úri et al., 2016), a two-fold elevated baseline ACE2 activity was measured on the first day of his admission (54.5 mU/L), which was then increased by a factor of 20 reaching an extreme peak (937.4 mU/L) by day 10 that may reflect the shedding of the enzyme from damaged cells. Although both IL-6 and ACE2 peaked at high levels, they did not change in parallel, instead a two-day shift was observed: decrease in IL-6 was accompanied by increase in ACE2 during the resolution of the severe clinical condition (Figure 1A).

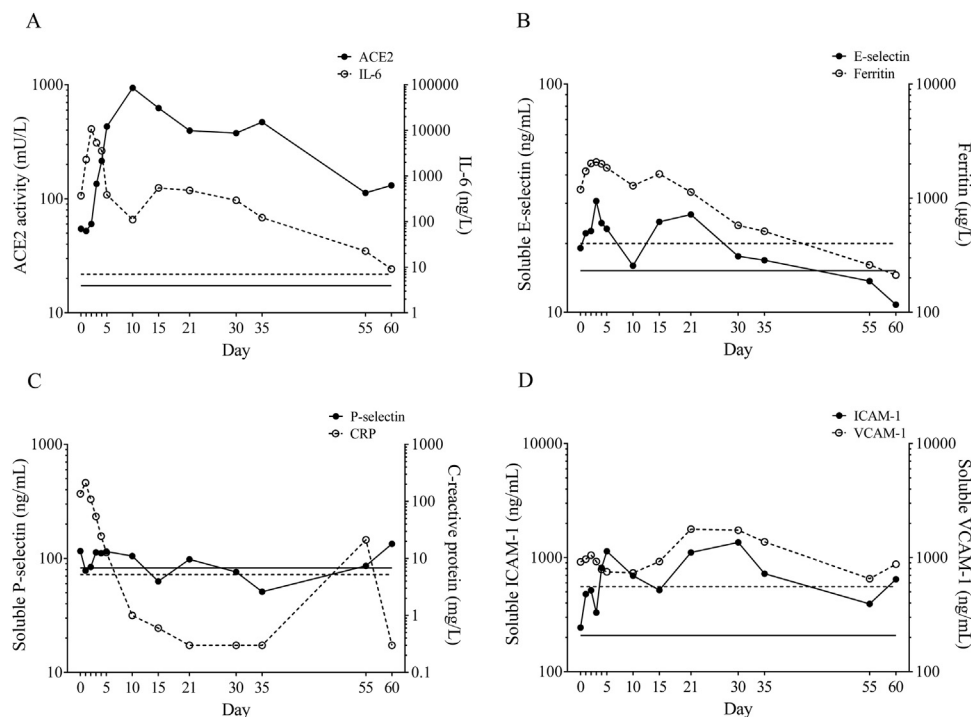

Figure 1. The analysis of circulating ACE2, IL-6, and endothelial biomarkers. (A) Circulating ACE2 activity with biomarkers of endothelial cell injury were measured in 13 different serum samples in parallel with routinely available laboratory parameters. Compared to IL-6, serum ACE2 activity showed extreme values with a “delay”; (B) both soluble E-selectin and ferritin correlated with IL-6 levels; (C) soluble P-selectin had no significant alteration, while CRP showed an IL-6-like time course; and (D) circulating ICAM-1 and VCAM-1 changed with a time course different from that of other biomarkers. Cut-off values are depicted by lines of identical types without symbols.

Based on the normal values of NT-pro-BNP (24.3 ± 19.1 ng/L) measured throughout the study period, cardiological disorders were unlikely to explain the extremely high circulating ACE2 levels. Total LDH activity was sustainedly increased (521 ± 59.6 U/L) and did not correlate with ACE2 activity ($r = 0.657$ and $p = 0.175$) (data not shown).

Soluble E-selectin, VCAM-1, ICAM-1, and P-selectin levels were proposed as biomarkers of endothelium dysfunction in cardiovascular disease (Szűk et al., 2016). They demonstrated two- to threefold higher serum levels than normal during the course of severe COVID-19 (Figure 1B–D) similar to a recent study (Tong et al., 2020). However, only the level of soluble E-selectin followed the clinical status of our patient and—similarly to ferritin and IL-6 levels—it returned to the normal range by the end of therapy (Figure 1B). In addition, the level of soluble E-selectin showed a strong positive correlation with that of ferritin ($r = 0.730$ and $p = 0.006$) (data not shown); therefore, it behaves as an inflammatory marker of endotheliitis described in COVID-19 (Varga et al., 2020).

Discussion and conclusion

Early diagnosis and effective clinical monitoring of COVID-19 are essential to prevent severe consequences or death (Borges do Nascimento et al., 2020). This is the first report on elevated circulating ACE2 and soluble E-selectin levels in severe COVID-19. Importantly, based on a delay in the time course of ACE2 activity as compared to inflammation-dependent biomarkers, we propose that the changes in ACE2 activity do not respond to pro-inflammatory signals in COVID-19. As the viral titers were still high when ACE2 activity peaked with about 40-fold over the normal range, it is intriguing to hypothesize that increased serum ACE2 may represent an endogenous protection against SARS-CoV-2 by blocking its binding sites for the cellular ACE2 receptor. Indeed, recombinant ACE2 was protective in animal studies against SARS-CoV-2 infections (Linsky et al., 2020) and intravenous recombinant ACE2 was beneficial in a severe case of COVID-19 (Zoufaly et al., 2020). However, the clinical value of recombinant ACE2 administration in COVID-19 needs to be confirmed by further clinical studies.

In conclusion, circulating ACE2 and soluble E-selectin levels are elevated as new biomarkers of severe lung disorder with vascular injury in COVID-19, and high serum ACE2 may contribute to the resolution of the disease.

Conflict of interest

There are no competing interests to declare among the authors of this work.

Ethical approval

The study was approved by the Scientific and Research Ethics Committee of the University of Debrecen and the Ministry of Human Capacities under the registration number of 32568-3/2020/EÜIG.

Contributions

BN designed the study, analyzed the data, and wrote the manuscript. ZF and MF performed the laboratory analyses, created the figures and assisted with writing the manuscript. ZS, RS, and IV provided the clinical data of the patient. AT, ZP, JK, EA, and MF

contributed to data interpretation and revised the manuscript. All authors discussed the results, commented on the manuscript and approved the final version of the manuscript.

Acknowledgments

We thank the patient for participating in this research. BN is a recipient of the Lajos Szodoray Grant and an OTKA Bridging Fund (Faculty of Medicine, University of Debrecen). Z.F. is supported by the ÚNKP-20-4-II-DE-197 New National Excellence Program of The Ministry for Innovation and Technology. This work was funded by the GINOP-2.3.2-15-2016-00043 (the project is cofinanced by the European Union and the European Regional Development Fund) and EFOP-3.6.2-16-2017-00006 (the project is cofinanced by the European Union and the European Social Fund) projects, grants from the National Research, Development and Innovation Office (FK 128809 (to MF) and K 132623 (to AT)). The research was financed by the Thematic Excellence Program of the Ministry for Innovation and Technology in Hungary (ED_18-1-2019-0028), within the framework of the thematic program of the University of Debrecen. No funding source had any role in the writing of the manuscript or the decision to submit.

Appendix A. Supplementary data

Supplementary material related to this article can be found, in the online version, at doi:<https://doi.org/10.1016/j.ijid.2020.11.184>.

References

- Borges do Nascimento IJ, von Groote TC, O'Mathúna DP, Abdulazeem HM, Henderson C, Jayarajah U, et al. Clinical, laboratory and radiological characteristics and outcomes of novel coronavirus (SARS-CoV-2) infection in humans: a systematic review and series of meta-analyses. *PLoS One* 2020;15:e0239235.
- Escher R, Breakey N, Lämmle B. Severe COVID-19 infection associated with endothelial activation. *Thromb Res* 2020;190:62.
- Garvin MR, Alvarez C, Miller JI, Prates ET, Walker AM, Amos BK, et al. A mechanistic model and therapeutic interventions for COVID-19 involving a RAS-mediated bradykinin storm. *Elife* 2020;9:e59177.
- Hoffmann M, Kleine-Weber H, Schroeder S, Krüger N, Herrler T, Erichsen S, et al. SARS-CoV-2 cell entry depends on ACE2 and TMPRSS2 and is blocked by a clinically proven protease inhibitor. *Cell* 2020;181: 271–80.e8.
- Huang C, Wang Y, Li X, Ren L, Zhao J, Hu Y, et al. Clinical features of patients infected with 2019 novel coronavirus in Wuhan, China. *Lancet* 2020;395:497–506.
- Linsky TW, Vergara R, Codina N, Nelson JW, Walker MJ, Su W, et al. De novo design of potent and resilient hACE2 decoys to neutralize SARS-CoV-2. *Science* 2020; doi: <http://dx.doi.org/10.1126/science.abe0075> (Epub ahead).
- Martincic Z, Skopec B, Renner K, Mavric M, Vovko T, Jereb M, et al. Severe immune thrombocytopenia in a critically ill COVID-19 patient. *Int J Infect Dis* 2020;99:269–71.
- Merad M, Martin JC. Pathological inflammation in patients with COVID-19: a key role for monocytes and macrophages 2020. *Nat Rev Immunol* 2020;20:355–62.
- Pedersen SF, Ho YC. SARS-CoV-2: a storm is raging. *J Clin Invest* 2020;130:2202–5.
- Szűk T, Fejes Z, Debreceni IB, Kerényi A, Édes I, Kappelmayer J, et al. Integrity[®] bare-metal coronary stent-induced platelet and endothelial cell activation results in a higher risk of restenosis compared to Xience[®] everolimus-eluting stents in stable angina patients. *Platelets* 2016;27:410–9.
- Tong M, Jiang Y, Xia D, Xiong Y, Zheng Q, Chen F, et al. Elevated expression of serum endothelial cell adhesion molecules in COVID-19 patients. *J Infect Dis* 2020;222:894–8.
- Úri K, Fagyas M, Kertész A, Borbély A, Jenei C, Bene O, et al. Circulating ACE2 activity correlates with cardiovascular disease development. *J Renin Angio Aldo Syst* 2016;17: 1470320316668435.
- Varga Z, Flammer AJ, Steiger P, Haberecker M, Andermatt R, Zinkernagel AS, et al. Endothelial cell infection and endotheliitis in COVID-19. *Lancet* 2020;395:1417–8.
- Zhang H, Penninger JM, Li Y, Zhong N, Slutsky AS. Angiotensin-converting enzyme 2 (ACE2) as a SARS-CoV-2 receptor: molecular mechanisms and potential therapeutic target. *Intensive Care Med* 2020;46:586–90.
- Zoufaly A, Poglitsch M, Aberle JH, Hoepfer W, Seitz T, Trautgott M, et al. Human recombinant soluble ACE2 in severe COVID-19. *Lancet Respir Med* 2020; doi: [http://dx.doi.org/10.1016/S2213-2600\(20\)30418-5](http://dx.doi.org/10.1016/S2213-2600(20)30418-5) (Epub ahead).