










Effect of short-term ischemia on microcirculation and wound healing of adipocutaneous flaps in the rat.

A brief report¹

Abel Molnar^I , Zsuzsanna Magyar^{II} , David Belkin Nachmias^{III} , Din Mann^{III} , Balazs Szabo^{IV} , Laszlo Toth^V , Norbert Nemeth^{VI} 

^I MD, Department of Operative Techniques and Surgical Research, Institute of Surgery, Faculty of Medicine, University of Debrecen, Hungary. Technical procedures, analysis and interpretation of data, manuscript preparation.

^{II} PhD, Department of Operative Techniques and Surgical Research, Institute of Surgery, Faculty of Medicine, University of Debrecen, Hungary. Technical procedures, analysis and interpretation of data, manuscript preparation.

^{III} MD, Department of Operative Techniques and Surgical Research, Institute of Surgery, Faculty of Medicine, University of Debrecen, Hungary. Technical procedures, measurements, acquisition of data.

^{IV} MD, Department of Operative Techniques and Surgical Research, Institute of Surgery, Faculty of Medicine, University of Debrecen, Hungary. Manuscript preparation.

^V PhD, Department of Pathology, Faculty of Medicine, University of Debrecen, Hungary. Histopathological examinations.

^{VI} PhD, DSc, Department of Operative Techniques and Surgical Research, Institute of Surgery, Faculty of Medicine, University of Debrecen, Hungary. Conception and design of the study, analysis and interpretation of data, manuscript preparation.

Abstract

Purpose: Composite flaps used in reconstructive surgery may intra- and postoperatively suffer from hypoperfusion and/or ischemia-reperfusion influencing wound healing. We aimed to follow-up the effect of ischemia on adipocutaneous flaps' wound healing and microcirculation.

Methods: In anesthetized rats groin flaps were formed bilaterally. In Control group the flaps were repositioned and sutured back. In Ischemia-Reperfusion (I/R) group before repositioning and suturing the flap pedicles were clamped for 60 minutes. Laser Doppler (LD) fluxmetry and temperature probes were applied on the cranial, central and caudal flap regions before/after preparation and ischemia, re-suturing, and on the 1st-3rd-5th-7th-14th postoperative days, before the final examinations and biopsies for histology.

Results: Flaps' skin temperature quickly recovered after repositioning. LD values were lower in the I/R group, reaching a significant level by the 3rd postoperative day, and remained lowered till the 14th day. The magnitude of alterations differed in the flap regions. Histologically normal wound healing process was seen, except for some I/R flaps, where hypertrophized mammary glands were found.

Conclusions: Short-term ischemia could influence flap microcirculation and wound healing, and may result in hypertrophized mammary glands. Laser Doppler could be used to evaluate intra- and postoperative microcirculatory changes and may have significance in predicting complications.

Key words: Ischemia. Reperfusion. Microcirculation. Wound Healing. Histology. Rats.

■ Introduction

Viability of various composite flaps is a key factor of the successful reconstructive operation. Numerous clinical and experimental studies demonstrated that microcirculatory disturbance may lead to flap failure¹⁻⁴. Mechanical damage during flap preparation and positioning, bending and torquation of pedicle's vessels, thrombosis, edema, inflammation, all may lead to complication, resulting in flap necrosis^{5,6}. However, several postoperative complications cannot be predicted easily. Intra- and postoperative monitoring of flap microcirculation may provide useful information for better understanding and following-up the ischemia-reperfusion-related alterations in tissue perfusion⁶⁻¹⁰.

Causes for flap ischemia and necrosis include: (1) preoperative ones, such as inadequate flap design and sizing, damaging flap's blood supply, previously radiated, operated or traumatized tissue, and risk from the patient's side (e.g., smoking, hypertension, etc), (2) intraoperative causes jeopardizing the flap tissues and its vasculature leading to early venous congestions, venous or arterial thrombosis, and (3) postoperative ones: hematoma, thrombosis, infection¹¹. Many of these factors can be investigated well in experimental conditions, revealing better the pathophysiological background.

Numerous microsurgical flap models are known used in rodents with various tissue composition and requiring different level of technical skills^{13,14}. Groin flap model is a feasible model to study adipocutaneous skin flap physiology and pathophysiology^{14,15}. However, the ischemic time in the models is different. Although the skin has a relatively wide ischemic tolerance, the border or reversible and irreversible alterations are still unknown. Investigating this issue, various techniques for monitoring flap perfusion and microcirculation provide useful data^{12,16-23}.

We hypothesized that even a short-term ischemia may influence flaps' wound healing, since the endothelium itself, existing in all tissues, is very sensitive for hypoxia^{9,24,25}. We also hypothesized that microcirculatory blood flux units differ at various sites of the flap and may predict the postoperative complications. In this study we aimed to investigate and follow-up the effect of a short-term ischemia and the following reperfusion on adipocutaneous flaps' microcirculation and wound healing.

■ Methods

Experimental animal, operative techniques and investigative protocol

The experiments were approved and registered by the University of Debrecen Committee of Animal Welfare (permission registration Nr.: 20/2011. UDCAW), in accordance with the relevant Hungarian Animal Protection Act (Law XVIII/1998). Seventeen male Crl:WI outbred rats (Toxi-Coop Ltd., Hungary; body-weight: 399.5±70.7g) were anesthetized with sodium-thiopental (60 mg/kg, i.p.).

Adipocutaneous groin flaps were prepared bilaterally, using an ellipsoid template, whose area was 8.24 cm². The skin incision line was pre-marked, also indicating the measurement points for temperature and microcirculation at the cranial, central and caudal region of the flaps. In the Control group (n=10) after 1 hour we repositioned and sutured the flaps with 32 stitches (4/0, Dexon), taking care of tension-free suturing. In the Ischemia-Reperfusion group (I/R, n=7) microvascular clips were placed on the flaps' pedicle containing the superficial inferior epigastric vessels. After 60 minutes of ischemia the clips were removed, and the flaps were repositioned and sutured as described above (Fig. 1, A-D).

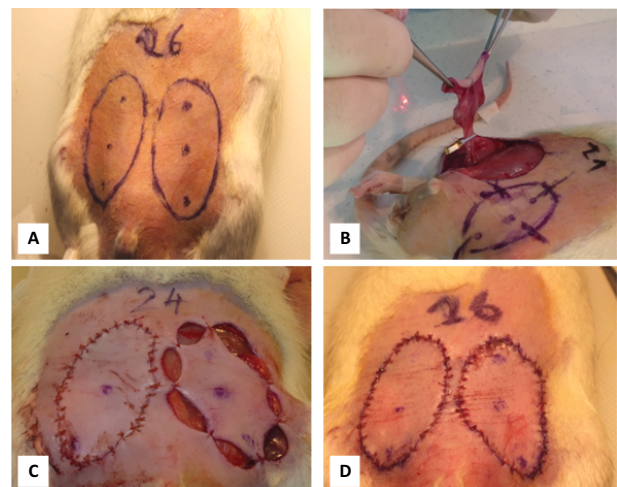

Figure 1 - Main steps of the experimental operations. **A:** marking bilaterally the groin flap incisions using a template, defining the laser Doppler measurements sites (cranial, central and caudal regions), **B:** after skin incision gentle preparation and elevation of the flap, and clamping of the pedicle (superficial inferior epigastric vessels), **C:** skin stitches, carefully balancing the stretching, **D:** sutured flaps.

Skin surface temperature and microcirculatory measurements were performed on the cranial, central and caudal flap regions before the skin incision (base), after flap preparation, by the end of ischemia (I-60/R-0), 5 minutes after removal of clips (R-5), after re-suturing, and on the 1st, 3rd, 5th, 7th and 14th postoperative days.

Besides daily wound control, Flunixin (2 mg/kg, s.c.) was administered on the 1st, 3rd, 5th postoperative days. To avoid autophagy, we used a plastic collar on the first few postoperative days. In case of suture insufficiency debridement and suture replacement were performed under anesthesia. Skin surface temperature and microcirculatory measurements were also performed on the 1st, 3rd, 5th, 7th and 14th postoperative days. On the 14th p.o. day in anesthesia, the flaps were excised for histological examinations.

Skin surface temperature and microcirculatory measurements

Skin temperature was measured using an infrared thermometer (Fig. 2A). A Laser Doppler (LD) fluxmetry (LD-01 Laser Doppler Tissue Flowmeter Experimetria Ltd., Hungary) with a standard pencil probe (MNP100XP, Oxford Optronix Ltd., UK) was used for monitoring skin microcirculation (Fig. 2B). The device provides a relative microcirculatory parameter, the so-called Blood Flux Unit (BFU), which is an integral over the velocity and number of moving red blood cells in the examined tissue territory (cca. 1 mm³)¹⁸. After stabilizing the recordings, 10-20-second periods (without artefacts) were analysed giving average BFU values (Fig. 2C)²².

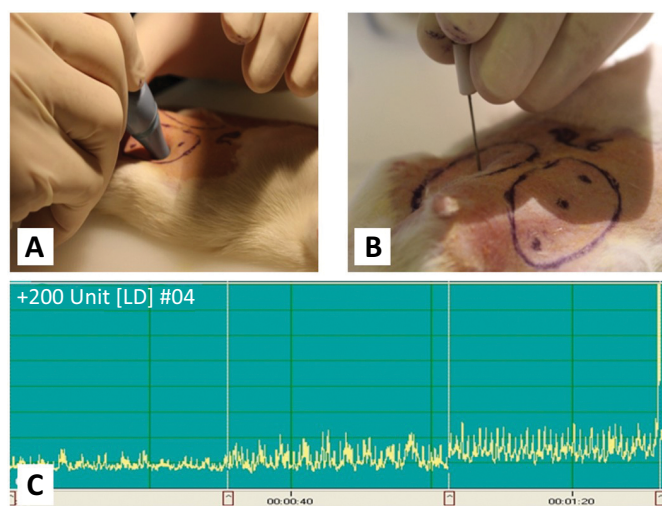

Figure 2 - Using infrared thermometer (A) and laser Doppler pencil probe (B) taken on the defined sites of flaps. C: representative laser Doppler recording of the measurement sites (from left to right: distal, central, proximal).

Histopathological examination

At the end of the 2-week follow-up period, the rats were anesthetized and the flaps were excised for histology. The excision area included the flap, the suture line and a 2-mm wide intact skin region as well. The excised tissue samples were fixed in 10% formaldehyde and sent to the Department of Pathology, where they were embedded in paraffin, and 4- μ m serial sections were performed. Hematoxylin and eosin (H & E) staining were used.

Statistical analysis

Data are presented as means \pm S.D. values. One-way and repeated measures ANOVA with Bonferroni or Dunn's

post hoc tests (depending on the normality of the data distribution) were used to analyze intra- and inter-group differences. The significance level was set at $p < 0.05$.

■ Results

Skin temperature

Skin temperature was slightly decreased on the flaps during the intra-operative period. There was no significant difference when comparing cranial, central and caudal regions of the flaps. Flaps' skin temperature quickly recovered after repositioning. In the I/R group, local temperature (cranial region) was significantly higher by the end of the operation, when the flaps were sutured (Fig. 3).

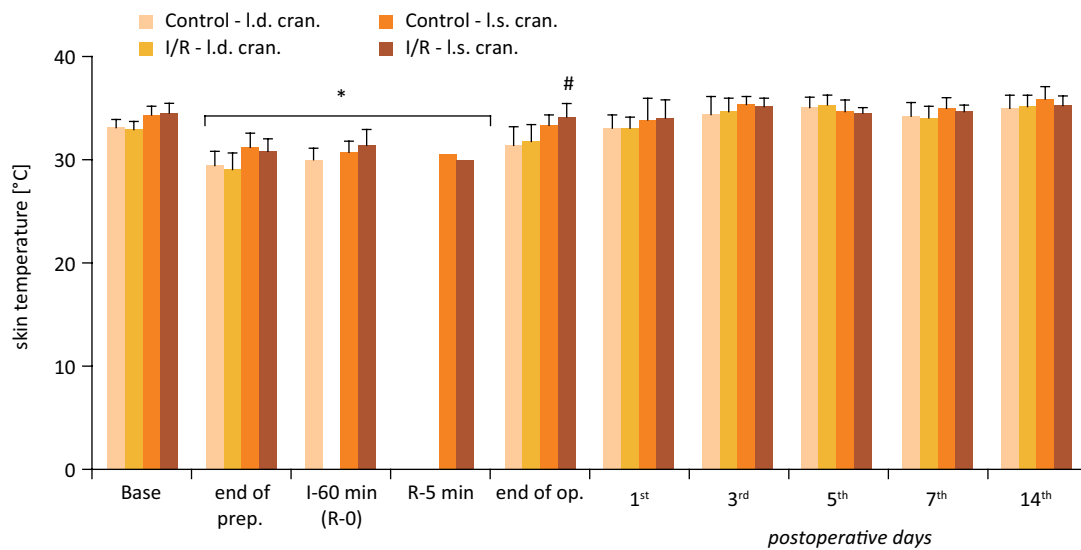

Figure 3 - Alterations of skin temperature of the right and left cranial region of the flaps (°C) in the Control and Ischemia-Reperfusion (I/R) groups. Base = before operation; I-60 = the end of the 60-minute ischemia; R-5 = the 5th minute of the reperfusion; Means \pm S.D.; * p <0.05 vs. Base; # p <0.05 vs. Control.

Microcirculation

Figures 4 to 6 show the BFU values relative to their base. In all flaps BFU values decreased by the end of preparation, and while the flaps were elevated and hanged only on the pedicles. The magnitude of alterations was larger in the cranial region of the flaps. After ischemia, during the early minutes of the reperfusion values were still decreased. Lower values were detected by the end of the operation as well,

when the sutures were finished. These values were significantly lower compared to the base values in both groups and in all flap regions. During the early postoperative days BFU values of I/R group were lower compared to the Control group. These differences were significant on the 3rd day in the cranial flap region (p =0.016), on the 7th and 14th days in the central flap region (p =0.035 and p =0.045, respectively), and closed to the significance level on the 5th day (central region, p =0.061).

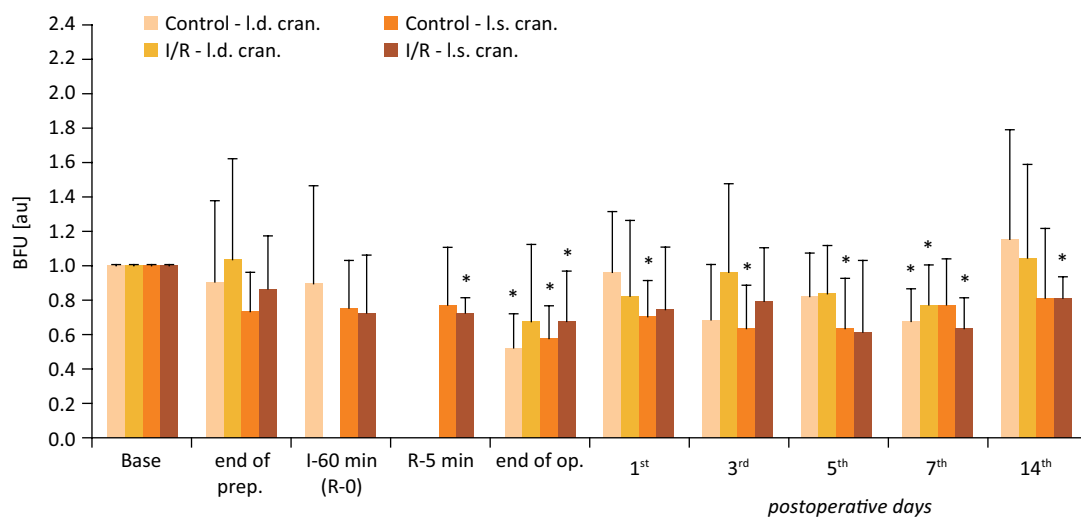

Figure 4 - Changes of blood flux unit (BFU) relative values versus base measured on the cranial region of the flaps in the Control and I/R groups. Base = before operation; I-60 = the end of the 60-minute ischemia; R-5 = the 5th minute of the reperfusion. Means \pm S.D.; * p <0.05 vs. Base.

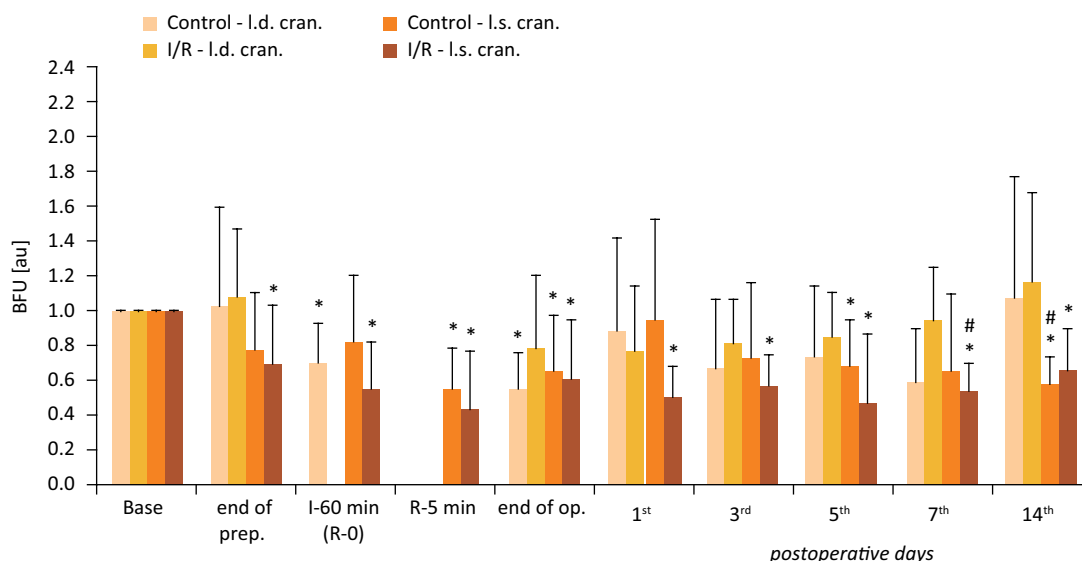

Figure 5 - Changes of blood flux unit (BFU) relative values versus base measured on the central region of the flaps in the Control and I/R groups. Base = before operation; I-60 = the end of the 60-minute ischemia; R-5 = the 5th minute of the reperfusion. Means \pm S.D.; * $p < 0.05$ vs. Base; # $p < 0.05$ vs. Control.

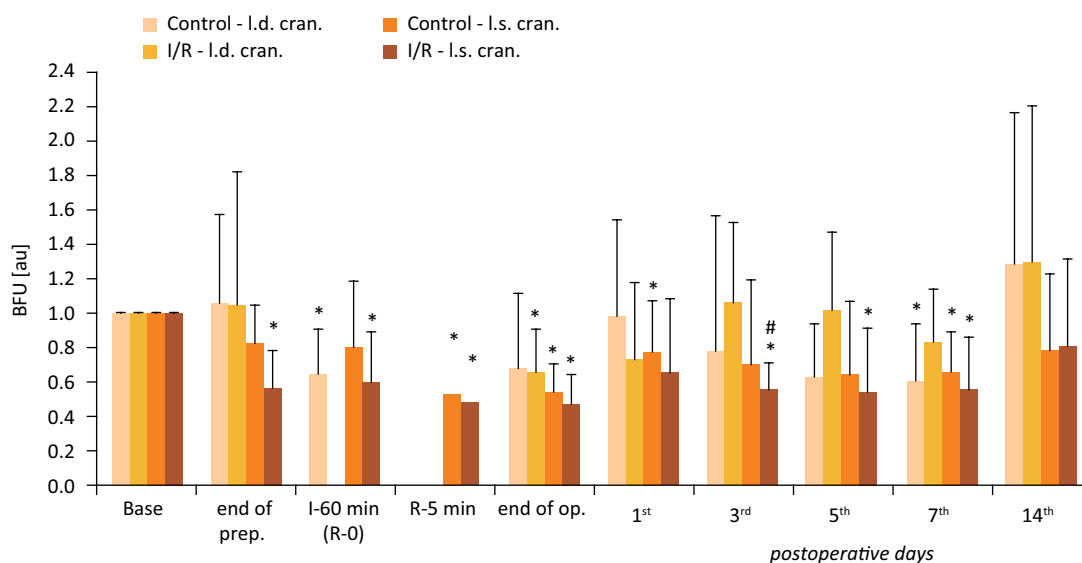

Figure 6 - Changes of blood flux unit (BFU) relative values versus base measured on the caudal region of the flaps in the Control and I/R groups. Base = before operation; I-60 = the end of the 60-minute ischemia; R-5 = the 5th minute of the reperfusion. Means \pm S.D.; * $p < 0.05$ vs. Base; # $p < 0.05$ vs. Control.

Histological findings

Histologically normal wound healing could be seen with granulation tissue formation at the suture

line. In some flaps of the I/R group, hypertrophied inguinal mammary glands were found in the subcutaneous region (Fig. 7).

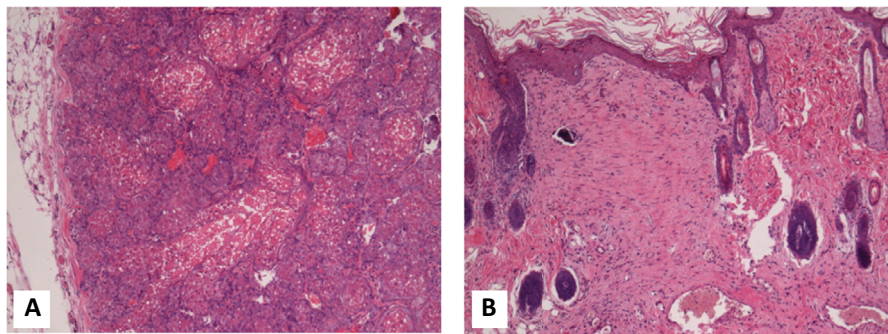

Figure 7 - Histology of the I/R-damaged flaps. **A:** Hypertrophized subcutaneous mammary glands. **B:** Site of the skin incision. Staining: H&E, M: 100x.

A case with complication

Rat number 13 of the Control group showed flap necrosis. The individual microcirculatory data were retrospectively analyzed in this case. The values of the necrotic and healing flap were compared to the contralateral intact flap. The decrease of BFU was

more prominent by the end of the operation. By the 1st day a rise in BFU was seen, the flap was swollen with congestion as well. The contralateral flap remained intact. On the 3rd and 7th days the flap necrosis was macroscopically obvious. By the 14th day BFU values normalized (Fig. 8).

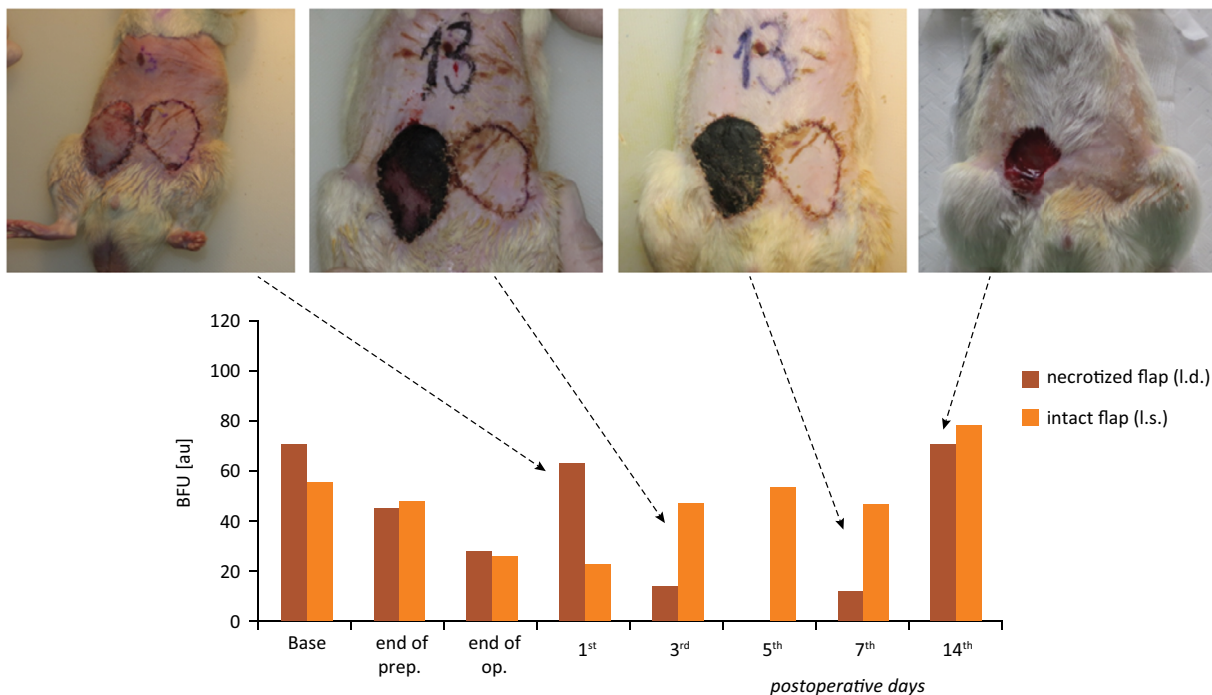

Figure 8 - Rat #13 showed wound healing complication, with abnormal changes in skin blood flux unit (BFU) during the pre-, intra- and post- operative measurements (*dashed arrows* shows the post-operative days and the abnormal flap).

■ Discussion

Rats are widely used in microsurgery training and research, including plastic and reconstructive

surgery^{13,14,26,27}. By its nature, animal models still are necessary in surgical pathophysiology research, but they also have limitations when extrapolating results to humans. Epigastric adipocutaneous flap is an easy

model; however, the rat vasculature shows similarities and differences as well, compared to human^{15,28-31}. In rats the angiosome of the inguinal region is supplied by the superficial inferior epigastric vessels. These vessels anastomose with the thoracoepigastric vessels and the perforator branches of inferior epigastric vessel through several connections in the central region of the abdomen. Once the inguinal skin flap was dissected and prepared, all of these anastomoses were cut and the circulation of the skin flap was reliant only on the superficial inferior epigastric vessels (Fig. 1B).

During the ischemic period several changes take an effect on the skin flap, such as endothelial damage, capillary thrombosis, among others^{2,29,32,33}. All can affect the wound healing of the flap. Collagenisation is the key component in the strength of the wound. During the first 4 weeks of the wound healing, the collagenogenesis is fast, and as a result, the wound tensile strength increases rapidly³⁴. After this period the maturation or remodeling will be the main process.

Common tools for monitoring flap viability are fluorescein dye and illumination with a Wood lamp, monitoring tissue pH and transcutaneous oxygen tension, surface temperature monitoring, Doppler ultrasound, transit-time ultrasound flowmeter, laser Doppler flowmetry (monitor, scan, confocal laser-scan)^{12,18-23}. Laser Doppler technique investigates capillary flow by the Doppler-shift in the laser beam that is backscattered from moving red blood cells. Several clinical studies showed that this method has relevance in decision-making to prevent flap failure. In this aspect the intra- or early postoperative monitoring has a great importance^{1,3,20}. In previous animal models the method was found to be useful to reflect or even predict postoperative complications⁴.

Ischemia-reperfusion damage of flaps and complications are accompanied by further changes in several parameters, being affected by the inflammatory processes and thrombotic events. In the other study part, Magyar *et al.* concluded that the operation and the wound healing affected micro-rheological parameters in the early postoperative period. In I/R-damaged flaps the alterations were exacerbated on the 3rd-5th postoperative days. In the complicated case of flap necrosis these parameters were markedly worsened³⁵. However, one of the obvious limitations of this study is the short ischemic time. Skin has a wide ischemic tolerance. Experimental models are known using much longer ischemic time, such as 4 to 8 hours¹⁰. It is important to mention that the ischemic tolerance of tissues differs. In this groin flap the vasculature, its endothelial layer has a shorter ischemic tolerance^{24,25}. In our model detectable differences were found in laser Doppler data, suggesting that

even a 1-hour ischemia and the reperfusion may cause alterations in flap perfusion.

Furthermore, the histological alterations that were seen in inguinal mammary glands in the subcutaneous fat layer also underline the importance of time factor and the necessity of reducing ischemic damage and preventing postoperative complications. In this experiment we used male rats. Compared to females, their mammary glands are dominantly lobuloalveolar with lower duct number but higher alveolus number, with frequent ductal and alveolar epithelial apoptosis^{36,37}. It is known that the effect of hypoxia in cells and tissues is dominantly modulated by the hypoxia-inducible factor 1 (HIF-1). Under normoxia the alpha unit of this heterodimeric transcription factor is degraded, while in hypoxia stabilizes HIF-1 α . In mammary glands, the HIF-1 α stimulates glucose uptake (via GLUT1 mechanism), anaerobic glycolysis, angiogenesis (by enhancing VEGF expression), and mammary development and lactation as well^{38,39}.

■ Conclusions

Short-term ischemia could influence flap microcirculation and wound healing, and may result in hypertrophied mammary glands in this rat model. Evaluating intra- and postoperative microcirculatory changes may have significance in predicting complications. Our findings suggest that Laser Doppler fluxmetry can be used in the clinical practice, as it can predict complications before the obvious macroscopic signs occur. Using it as an additive tool can help the surgeon to intervene before flap complications arise.

■ Acknowledgement

The technical and laboratory staff of the Department of Operative Techniques and Surgical Research, Faculty of Medicine, University of Debrecen.

■ References

1. Jones BM, Mayou BJ. The Laser Doppler flowmeter for microvascular monitoring: a preliminary report. *Br J Plast Surg.* 1982;35:147-9.
2. Siemionow M, Arslan E. Ischemia/reperfusion injury: a review in relation to free tissue transfers. *Microsurgery.* 2004;24(6):468-75. doi:10.1002/micr.20060.
3. Mücke T, Rau A, Merezas A, Loeffelbein DJ, Wagenpfeil S, Mitchell DA, Wolff KD, Steiner T. Identification of perioperative risk factor by laser-doppler spectroscopy after free flap perfusion in the head and neck: a prospective clinical study. *Microsurgery.* 2014;34(5):345-51. doi: 10.1002/micr.22206.

4. Klarik Z, Tamas R, Toth E, Kiss F, Kovacs EL, Jäckel M, Furka I, Nemeth N. Intra and postoperative evaluations of microcirculation and micro-rheological parameters in a rat model of musculocutaneous flap ischemia-reperfusion. *Acta Cir Bras.* 2015;30(8):551-60. doi: 10.1590/S0102-865020150080000006.
5. Honrado CP, Murakami CS. Wound healing and physiology of skin flaps. *Facial Plast Surg Clin North Am.* 2005;13(2):203-14. doi:10.1016/j.fsc.2004.11.007.
6. van den Heuvel MG, Buurman WA, Bast A, van der Hulst RR. Review: Ischaemia-reperfusion injury in flap surgery. *J Plast Reconstr Aesthet Surg.* 2009;62(6):721-6. doi: 10.1016/j.bjps.2009.01.060.
7. Suzuki S, Miyachi Y, Niwa Y, Isshiki N. Significance of reactive oxygen species in distal flap necrosis and its salvage with liposomal SOD. *Br J Plast Surg.* 1989;42(5):559-64. doi: 10.1016/0007-1226(89)90045-3.
8. Eltzschig H, Eckle T. Ischemia and reperfusion – from mechanism to translation. *Nat Med.* 2011;17(11):1391-401. doi: 10.1038/nm.2507.
9. Chan CK, Vanhoutte PM. Hypoxia, vascular smooth muscles and endothelium *Acta Pharmaceutica Sinica B.* 2013;3(1):1-7. doi: 10.1016/j.apsb.2012.12.007.
10. Ballestín A, Casado JG, Abellán E, Vela FJ, Álvarez V, Usón A, López E, Marinero F, Blázquez R, Sánchez-Margallo FM. Ischemia-reperfusion injury in a rat microvascular skin free flap model: a histological, genetic, and blood flow study. *PLoS One.* 2018;13(12):e0209624. doi: 10.1371/journal.pone.0209624.
11. Brown JS, Devine JC, Magennis P, Sillifant P, Rogers SN, Vaughan ED. Factors that influence the outcome of salvage in free tissue transfer. *Br J Oral Maxillofac Surg.* 2003;41(1):16-20. doi: 10.1016/s0266-4356(02)00260-7.
12. Chao AH, Meyerson J, Povoski SP, Kocak E. A review of devices used in the monitoring of microvascular free tissue transfers. *Expert Rev Med Devices.* 2013;10(5):649-60. doi: 10.1586/17434440.2013.827527.
13. Zhang F, Lineaweaver WC, Kao SD, Walker R, Tonken Heidi P. Manual of experimental muscle flap and organ transplantation models in the rat. Surgical Specialties Corporation, Manufacturers of Sharpoint, Reading, CA; 1996.
14. Zhang F, Sones WD, Lineaweaver WC. Microsurgical flap models in the rat. *J Reconstr Microsurg.* 2001;17(3):211-21. doi: 10.1055/s-2001-14353.
15. Petry JJ, Wortham KA. The anatomy of the epigastric flap in the experimental rat. *Plast Reconstr Surg.* 1984;74(3):410-3. doi: 10.1097/00006534-198409000-00014.
16. Salgado CJ, Moran SL, Mardini S. Flap monitoring and patient management. *Plast Reconstr Surg.* 2009;124(6 Suppl):e295-302. doi: 10.1097/PRS.0b013e3181b0f07b.
17. Jung F, Leithäuser B, Landgraf H, Jünger M, Franzeck U, Pries A, Sternitzky R, Franke RP, Forconi S, Ehrly AM. Laser Doppler flux measurement for the assessment of cutaneous microcirculation - critical remarks. *Clin Hemorheol Microcirc.* 2013;55(4):411-6. doi: 10.3233/CH-131778.
18. Leahy MJ. Microcirculation imaging. Wiley-Blackwell; 2012.
19. Selber JC, Garvey PB, Clemens MW, Chang EI, Zhang H, Hanasono MM. A prospective study of transit-time flow volume measurement for intraoperative evaluation and optimization of free flaps. *Plast Reconstr Surg.* 2013;131(2):270-81. doi: 10.1097/PRS.0b013e3182789c91.
20. Tschumi C, Seyed Jafari SM, Rothenberger J, Van de Ville D, Keel M, Krause F, Shafighi M. Post-operative monitoring of free muscle transfers by Laser Doppler Imaging: a prospective study. *Microsurgery.* 2015;35(7):528-35. doi: 10.1002/micr.22469.
21. Pafitanis G, Raveendran M, Myers S, Ghanem AM. Flowmetry evolution in microvascular surgery: a systematic review. *J Plast Reconstr Aesthet Surg.* 2017;70(9):1242-51. doi: 10.1016/j.bjps.2017.05.010.
22. Nemeth N, Szabo A. Microcirculation. In: Chen H, Martins PN, eds. *Advances in experimental surgery.* Nova Science Publishers; 2017. p. 317-57.
23. Kohlert S, Quimby AE, Saman M, Ducic Y. Postoperative free-flap monitoring techniques. *Semin Plast Surg.* 2019;33(1):13-6. doi: 10.1055/s-0039-1677880.
24. Tretyakov AV, Farber HW. Endothelial cell tolerance to hypoxia. Potential role of purine nucleotide phosphates. *J Clin Invest.* 1995;95(2):738-44. doi: 10.1172/JCI117721.
25. Vince VV, Christmas B, Midgley AW, McNaughton RL, Madden LA. Hypoxia mediated release of endothelial microparticles and increased association of S100A12 with circulating neutrophils. *Oxid Med Cell Longev.* 2009;2(1):2-6.
26. Okşar HS, Coşkunfirat OK, Özgentaş HE. Perforator-based flap in rats: a new experimental model. *Plast Reconstr Surg.* 2001;108(1):125-31. doi: 10.1097/00006534-200107000-00018.
27. Ozkan O, Koshima I, Gonda K. A supermicrosurgical flap model in the rat: a free true abdominal perforator flap with a short pedicle. *Plast Reconstr Surg.* 2006;117(2):479-85. doi: 10.1097/01.prs.0000197215.94170.b8.
28. Nakajima H, Fujino T, Adachi S. A new concept of vascular supply to the skin and classification of skin flaps according to their vascularization. *Ann Plast Surg.* 1986;16(1):1-19. doi: 10.1097/0000637-198601000-00001.
29. Miles DA, Crosby NL, Clapson JB. The role of the venous system in the abdominal flap of the rat. *Plast Reconstr Surg.* 1997;99(7):2030-3. doi: 10.1097/00006534-199706000-00032.
30. Casal D, Pais D, Iria I, Videira PA, Mota-Silva E, Alves S, Mascarenhas-Lemos L, Pen C, Vassilenko V, Goyri-O'Neill J. Blood supply to the integument of the abdomen of the rat: a surgical perspective. *Plast Reconstr Surg Glob Open.* 2017;5(9):e1454. doi: 10.1097/GOX.0000000000001454.
31. Taylor GI, Minabe T. The angiosomes of the mammals and other vertebrates. *Plast Reconstr Surg.* 1992;89(2):181-215. doi: 10.1097/00006534-199202000-00001.
32. Hjortdal VE, Sinclair T, Kerrigan CL, Solymoss S. Arterial ischemia in skin flaps: microcirculatory intravascular thrombosis. *Plast Reconstr Surg.* 1994;93(2):375-385. doi: 10.1097/00006534-199402000-00024.
33. Matsumoto NM, Aoki M, Nakao J, Peng WX, Takami Y, Umezawa H, Akaishi S, Ohashi R, Naito Z, Ogawa R. Experimental rat skin flap model that distinguishes between venous congestion and arterial ischemia: the reverse u-shaped bipedicle superficial inferior epigastric artery and venous system flap. *Plastic Reconstr Surg.* 2017;139(1):79e-84e. doi: 10.1097/PRS.0000000000002900.

34. Levenson SM, Geever EF, Crowley LV, Oates JF, Berard CW, Rosen H. Healing of rat skin wounds. *Ann Surg.* 1965;161(2):293-308.
35. Magyar Z, Molnar A, Nachmias DB, Mann D, Sogor V, Mester A, Peto K, Nemeth N. Impact of groin flap ischemia-reperfusion on red blood cell micro-rheological parameters in a follow-up study on rats. *Clin Hemorheol Microcirc.* 2017. doi: 10.3233/CH-170277. [Epub ahead of print]
36. Lucas JN, Rudmann DG, Credille KM, Irizarry AR, Peter A, Snyder PW. The rat mammary gland: morphologic changes as an indicator of systemic hormonal perturbations induced by xenobiotics. *Toxicol Pathol.* 2007;35(2):199-207. doi: 10.1080/01926230601156260.
37. Wang XJ, Bartolucci-Page E, Fenton SE, You L. Altered mammary gland development in male rats exposed to genistein and methoxychlor. *Toxicol Sci.* 2006;91(1):93-103. doi: 10.1093/toxsci/kfj120.
38. Shao Y, Zhao FQ. Emerging evidence of the physiological role of hypoxia in mammary development and lactation. *J Anim Sci Biotechnol.* 2014;5(1):9. doi: 10.1186/2049-1891-5-9.
39. Rausch LK, Netzer NC, Hoegel J, Pramsohler S. The linkage between breast cancer, hypoxia, and adipose tissue. *Front Oncol.* 2017;7:211. doi: 10.3389/fonc.2017.00211.

Correspondence:

Norbert Nemeth
Department of Operative Techniques and Surgical Research
Institute of Surgery, Faculty of Medicine, University of Debrecen
H-4032 Debrecen, Nagyerdei krt. 98 Hungary
Phone/Fax: +36-52-416-915
nemeth@med.unideb.hu

Conflict of interest: none

Financial source: Bridging Fund, Faculty of Medicine, University of Debrecen

Received: Aug 19, 2019

Reviewed: Oct 21, 2019

Accepted: Nov 18, 2019

¹Research performed at Department of Operative Techniques and Surgical Research, Institute of Surgery, Faculty of Medicine, University of Debrecen, Hungary.

This is an Open Access article distributed under the terms of the Creative Commons Attribution License, which permits unrestricted use, distribution, and reproduction in any medium, provided the original work is properly cited.

